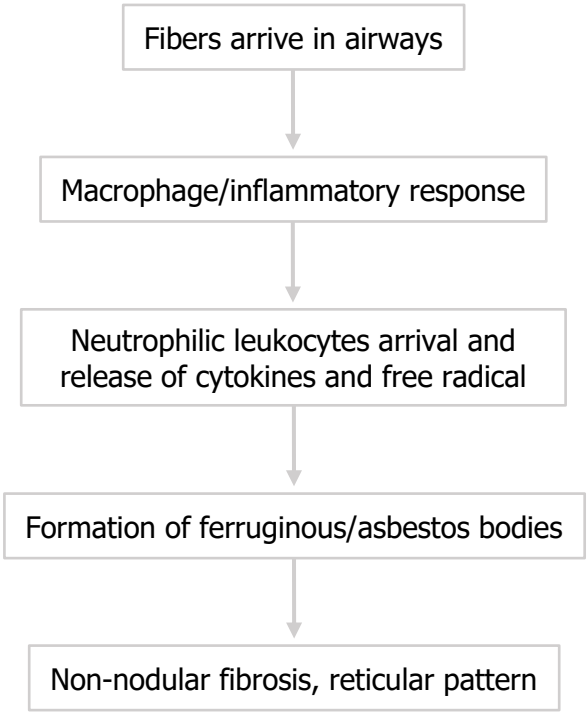
Fibers arrive in airways
Macrophage/inflammatory response
Neutrophilic leukocytes arrival and release of cytokines and free radical
Formation of ferruginous/asbestos bodies
Non-nodular fibrosis, reticular pattern